

# Dermatopathology

## Sample Submission Form

Formalin fixed specimen: Ensure sample is fully immersed. Label, double bag, and ship in a crush-proof container.  
Fresh specimen: Contact Pathology before shipping. Wrap tissue in saline-soaked gauze, label, double bag and ship with a cooling pack for priority overnight arrival. Include a completed copy of the Sample Submission Form

**UC Davis Veterinary Medical Teaching Hospital – Anatomic Pathology**

1 Garrod Drive, Building VM3A, Rm 1346, Davis, CA 95616-5270  
 (530) 752-1368; fax: (530) 752-7242; email: [dermvets@ucdavis.edu](mailto:dermvets@ucdavis.edu)  
[http://www.vetmed.ucdavis.edu/vmth/lab\\_services/anatomic\\_pathology/consulting/dermpath.cfm](http://www.vetmed.ucdavis.edu/vmth/lab_services/anatomic_pathology/consulting/dermpath.cfm)

**Dr. Verena K. Affolter**; DVM, PhD Diplomate ECVF

**Dr. Catherine A. Outerbridge**; DVM, MVSc, Diplomate ACVIM and ACVD

### Referring Clinic

Clinic/ Referring Veterinarian:	
Address:	
Phone:	Fax:
Email:	Reporting method (select one) <input type="checkbox"/> e-mail <input type="checkbox"/> fax

### Patient Information

Owner's last name:		Species:	
Animal name/ID:		Breed:	
Sex:	Age/DOB:	Coat color	

### Laboratory Testing

Specimen type:		Collection date:	
		Digital photos submitted: <input type="checkbox"/> Yes <input type="checkbox"/> No	
Test(s) requested: <input type="checkbox"/> Histology (full description) <input type="checkbox"/> Clinical dermatology consult (additional form required)			
Differential Diagnoses:			

### Clinical Presentation

Clinical History:
-------------------

**Clinical Presentation**

Diagnostic test performed and results:

Therapy and response (if any):

**Skin lesions**

Clinical description (attach images, as needed):



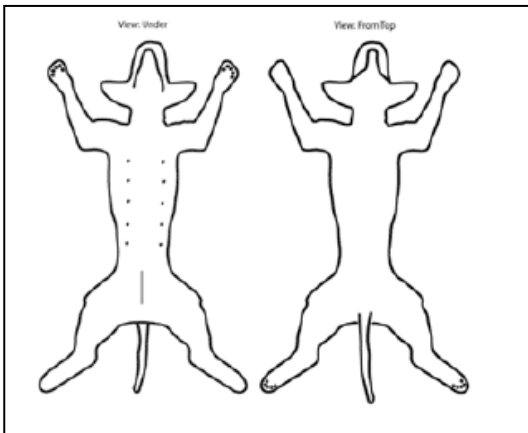

- |                                       |  |
|---------------------------------------|--|
| <input type="checkbox"/> macules      | <input type="checkbox"/> scales            |
| <input type="checkbox"/> papules      | <input type="checkbox"/> alopecia          |
| <input type="checkbox"/> nodules      | <input type="checkbox"/> crusts            |
| <input type="checkbox"/> mass         | <input type="checkbox"/> hyperpigmentation |
| <input type="checkbox"/> collarrettes | <input type="checkbox"/> depigmentation    |
| <input type="checkbox"/> pustules     | <input type="checkbox"/> erosions          |
| <input type="checkbox"/> vesicles     | <input type="checkbox"/> ulcers            |
| <input type="checkbox"/> bullae       | <input type="checkbox"/> fissures          |
| <input type="checkbox"/> wheals       | <input type="checkbox"/> lichenification   |
| <input type="checkbox"/> erythema     | <input type="checkbox"/> crusts            |

**Additional information**